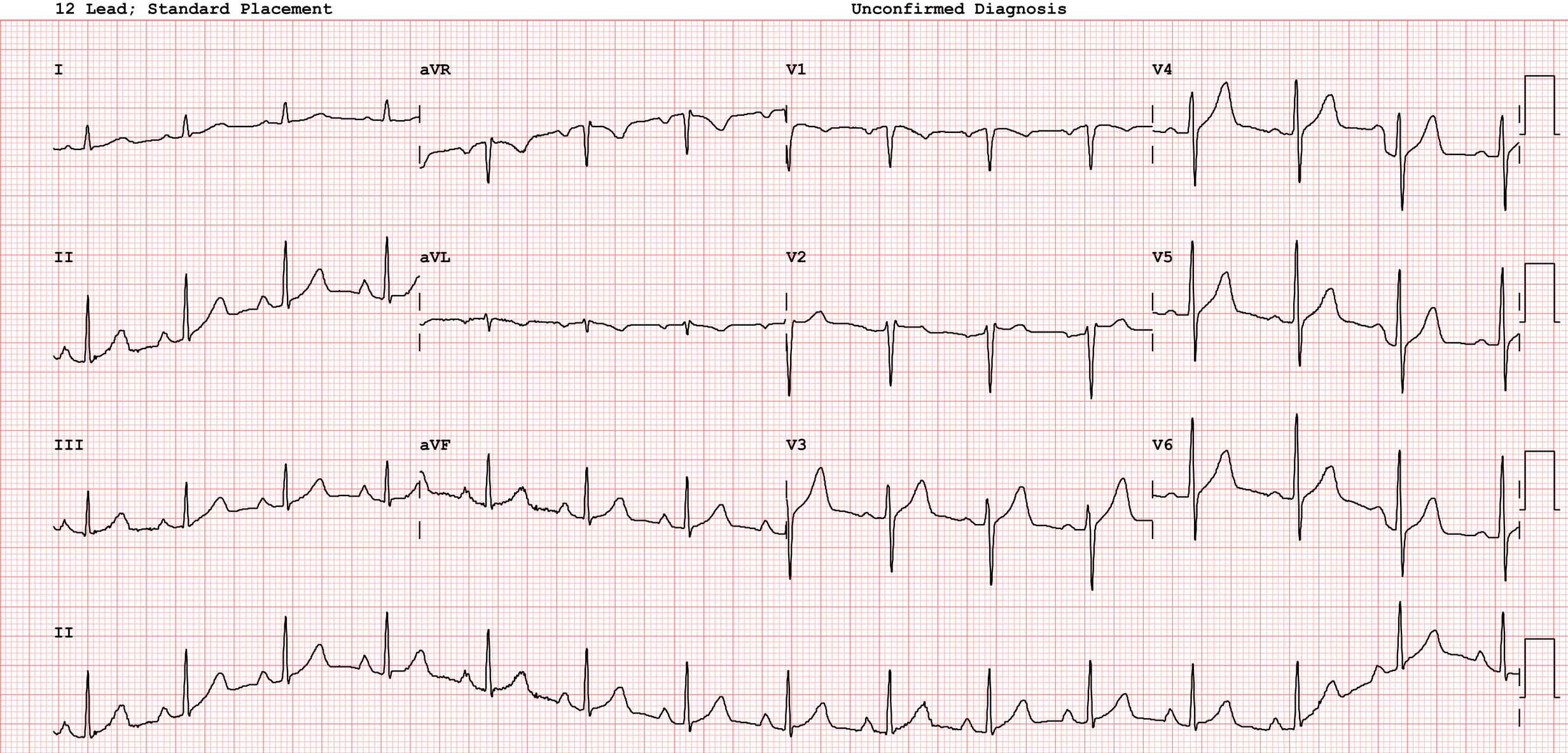
ADAMALA SUDHAKAR REDDY 28/08/2020 17:38:49

57 Years Male SRINIVASA HEART CENTRE,HNK,WGL.

Rate	87	. SINUS RHYTHM	normal P axis, V-rate 50- 99
RR	690	. PROBABLE LEFT ATRIAL ENLARGEMENT	P >50mS, <-0.10mV V1
PR	162	. RSR' IN V1 OR V2, RIGHT VCD OR RVH	QRS area positive & R' V1/V2
QRSD	77	. ST ELEVATION SUGGESTS ACUTE PERICARDITIS	ST >0.10mV, ant/lat/inf
QT	344	. BASELINE WANDER IN LEAD(S) II,aVR,aVF	
QTcB	414		
QTcF	389		
--AXIS--			
P	74		
QRS	63		
T	72		

- ABNORMAL ECG -

12 Lead; Standard Placement Unconfirmed Diagnosis



Device: Speed: 25 mm/sec Limb: 10 mm/mV Chest: 10.0 mm/mV F 60~ 0.15-150 Hz 100B CL P?